

MEIBOGRADE



GLANDS STRUCTURE & TELANGIECTASIA

Grade 0

0% lossHealthy patient

No telangiectasia Full straight glands

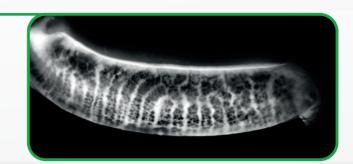



Grade 1

1 to 25% loss Signs of MGD appear

Few telangiectasia

Tortuous glands

Clogged glands

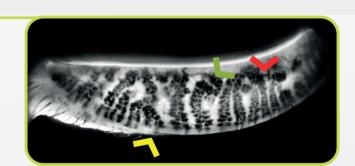



Grade 2

26 to 50% lossPathological patient

Several telangiectasia Dilated glands Atrophied glands

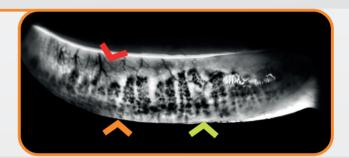



Grade 3

51 to 75% lossPathological patient

Several telangiectasia Atrophied glands Many disapeared glands

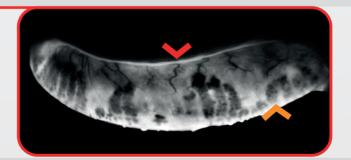



Grade 4

76 to 100% lossPathological patient

Several telangiectasia Atrophied glands Many disapeared glands

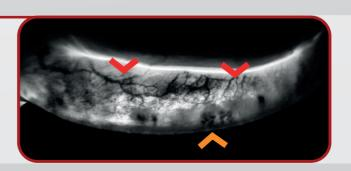



1/2

C. diag MEIBOGRADE

MEIBUM QUALITY

Grade 0

Clear liquid meibumHealthy patient



Grade 1

Cloudy / pasty meibumSigns of MGD appear

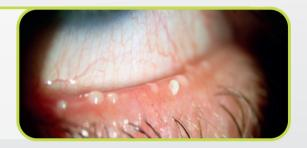

Grade 2

Toothpaste-like meibumPathological patient

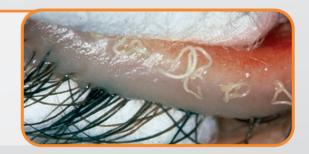

Grade 3

Nothing (blocked glands)Pathological patient





Find out more about **C.Diag® imaging platform**





(S-Meibograde_C.Diag_BC2_250408